



Case 13

- The patient had foot abscess after he forced to stay in bed for a long time because of a surgery. The abscess was debrided, a pyocenosia was made, and the dead tissues were removed.
- After applying REGEN-D the wound recovered completely.
- Attended doctor: Dr. Bilal Hamad.



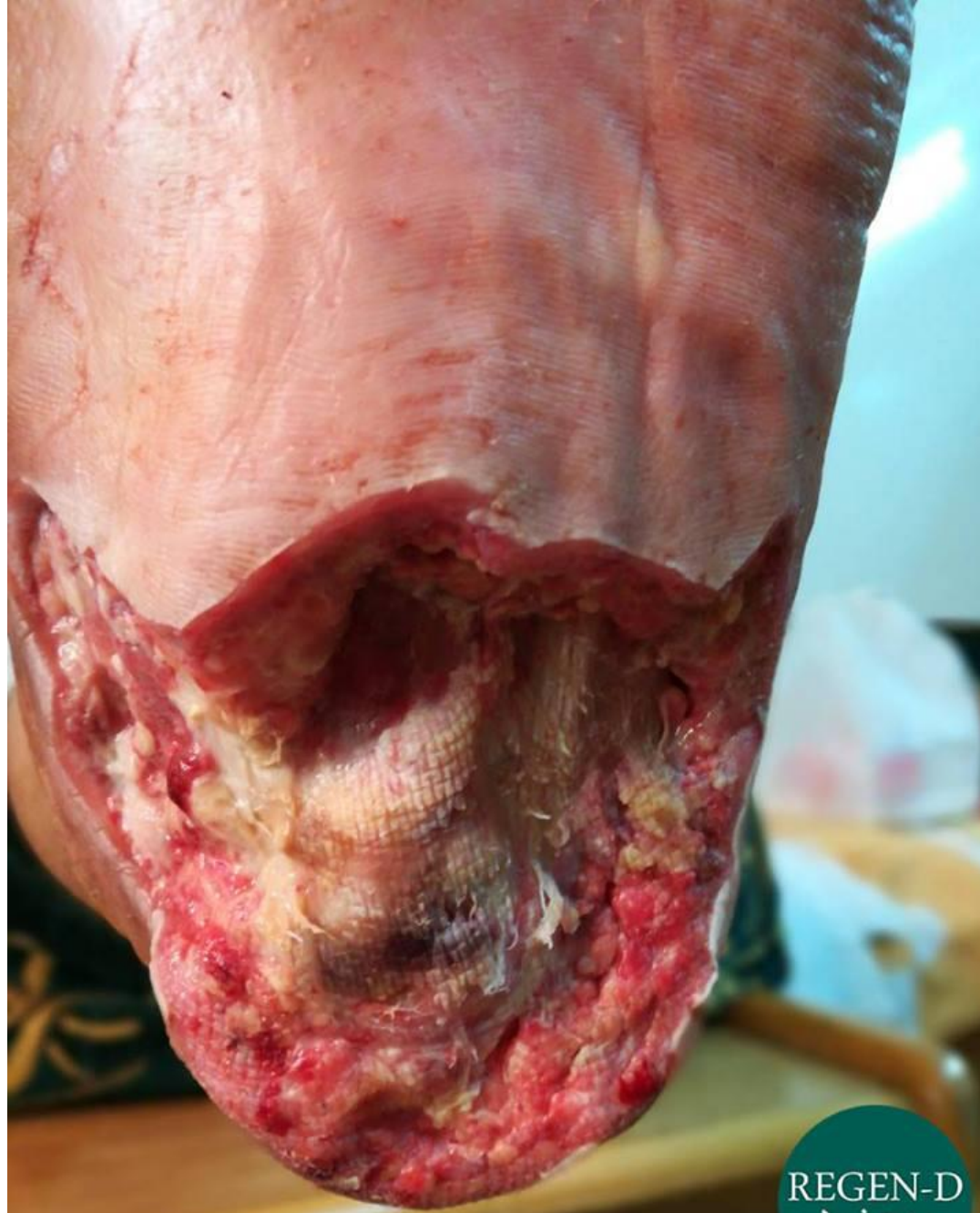

الصورة الأولى

REGEN-D
ريجن-د



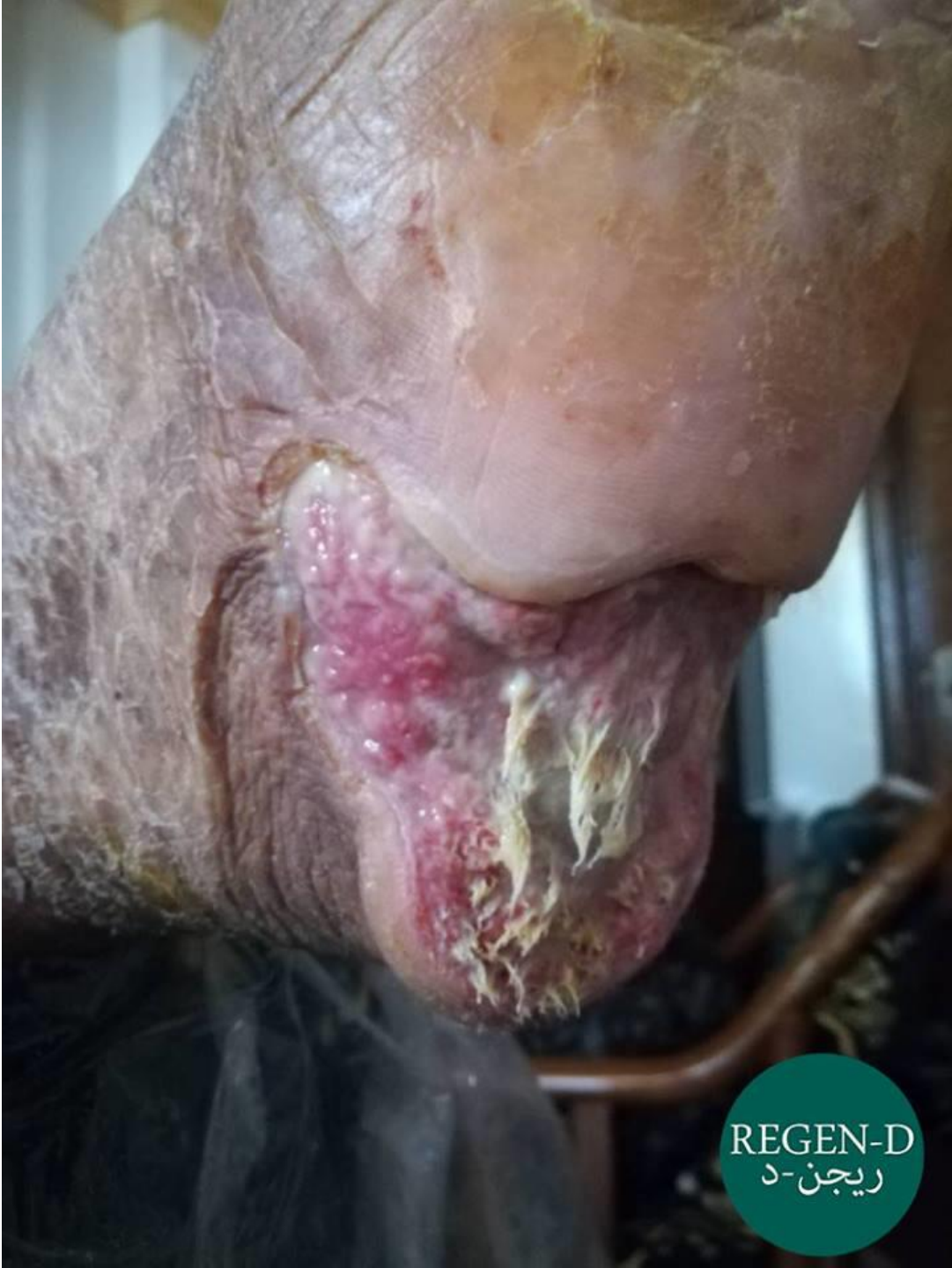

REGEN-D
ریجن-د



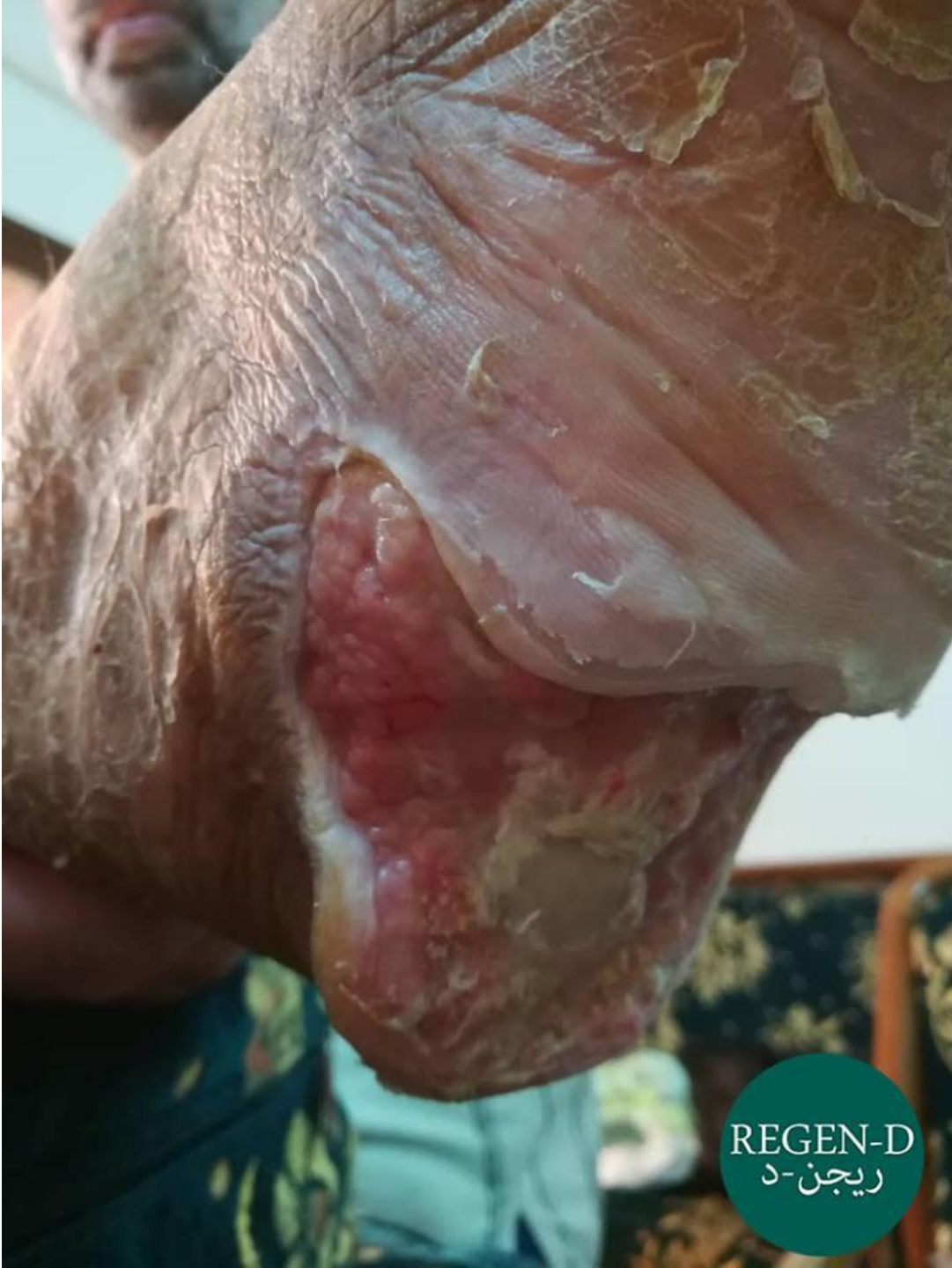

REGEN-D
ریجن-د



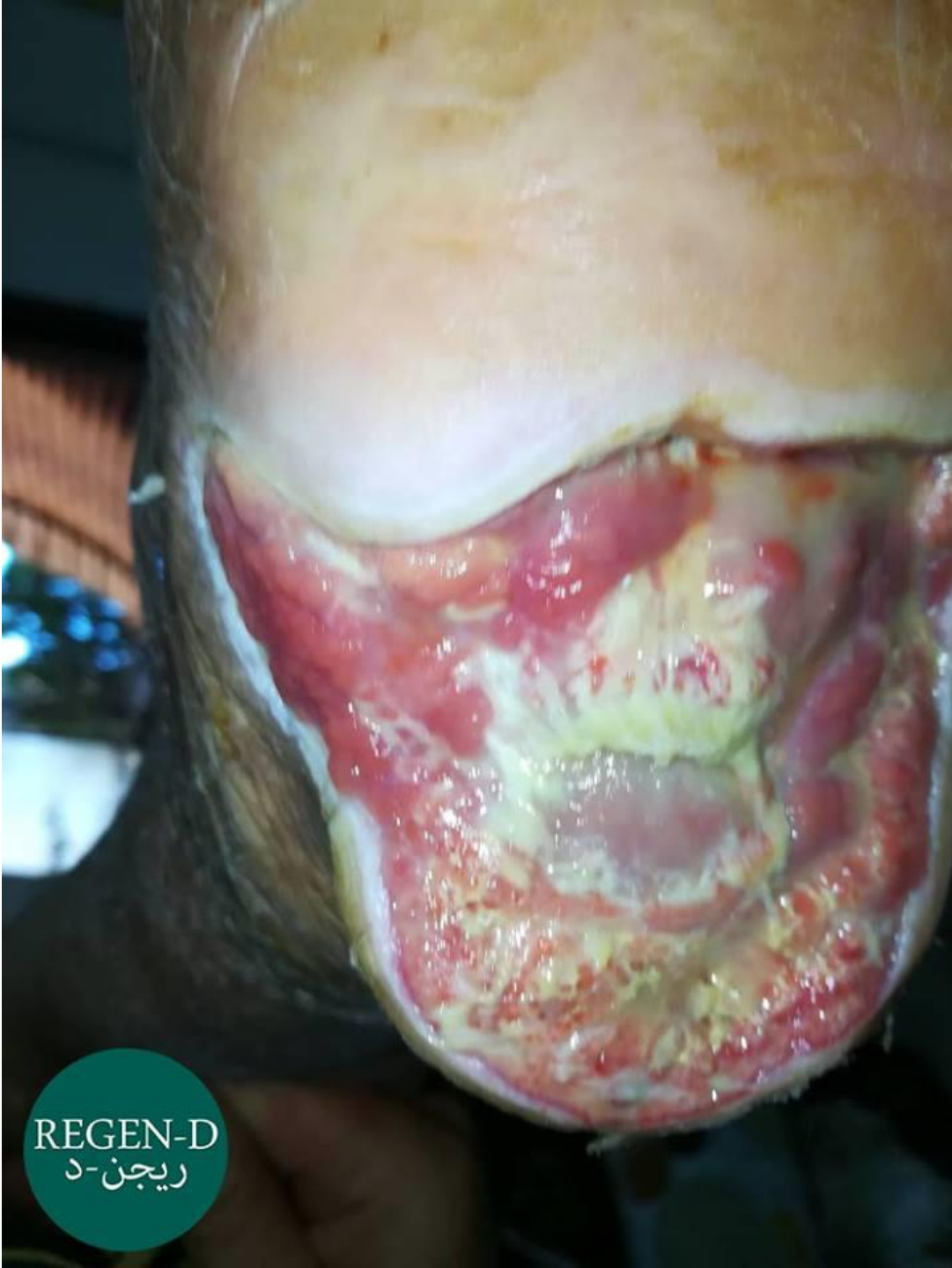

REGEN-D
ریجن-د



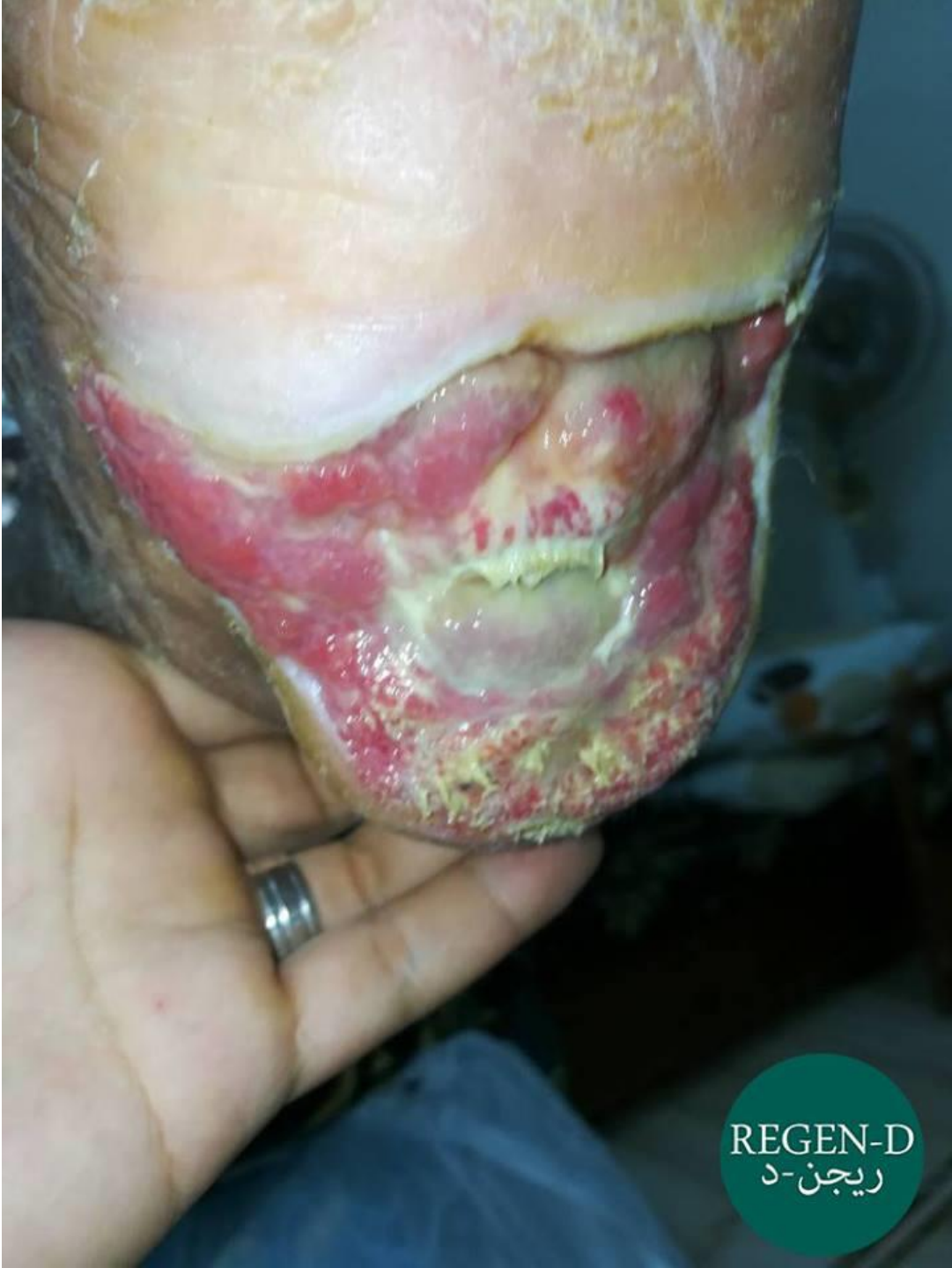

REGEN-D
ریجن-د



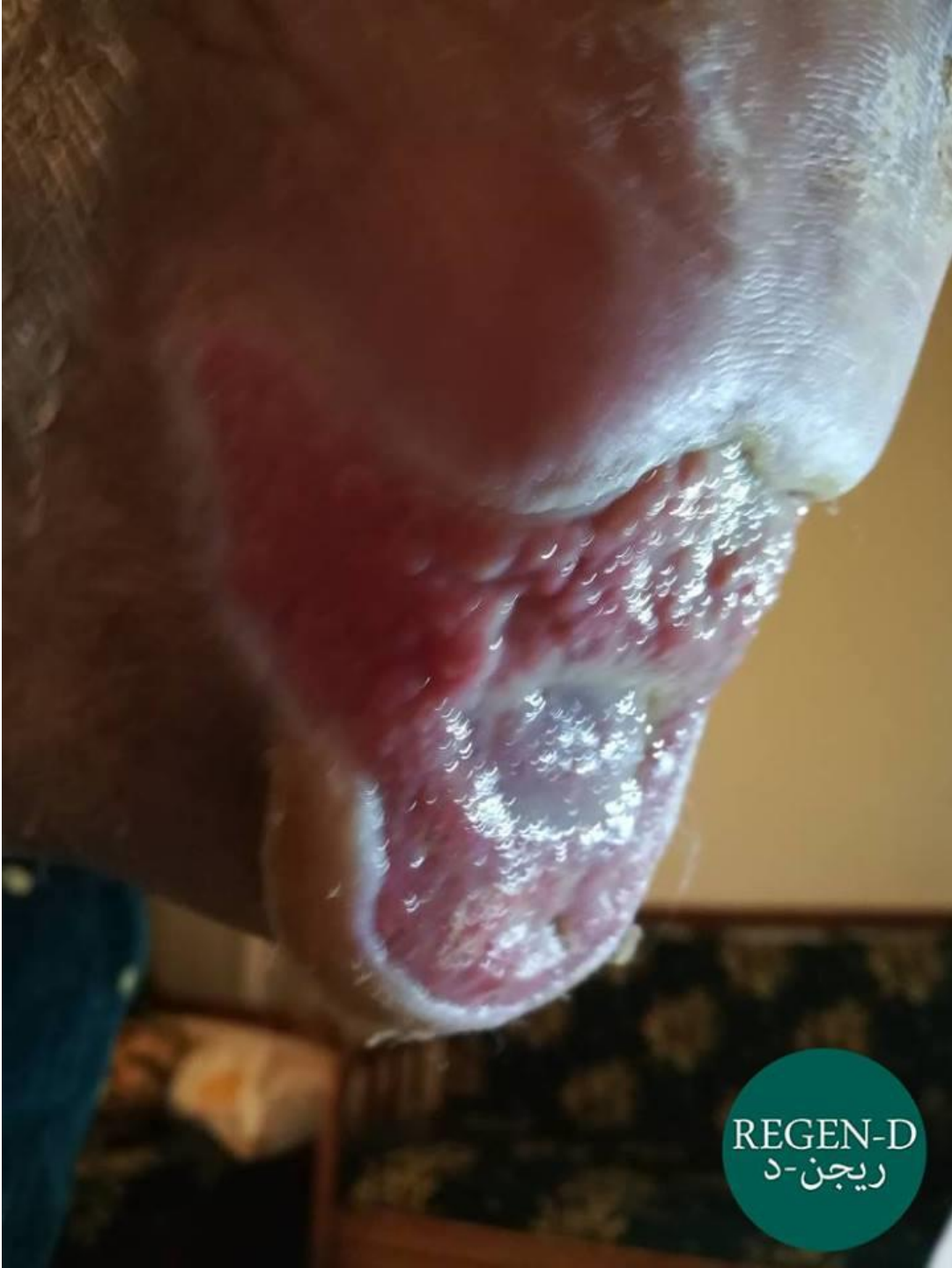

REGEN-D
ریجن-د



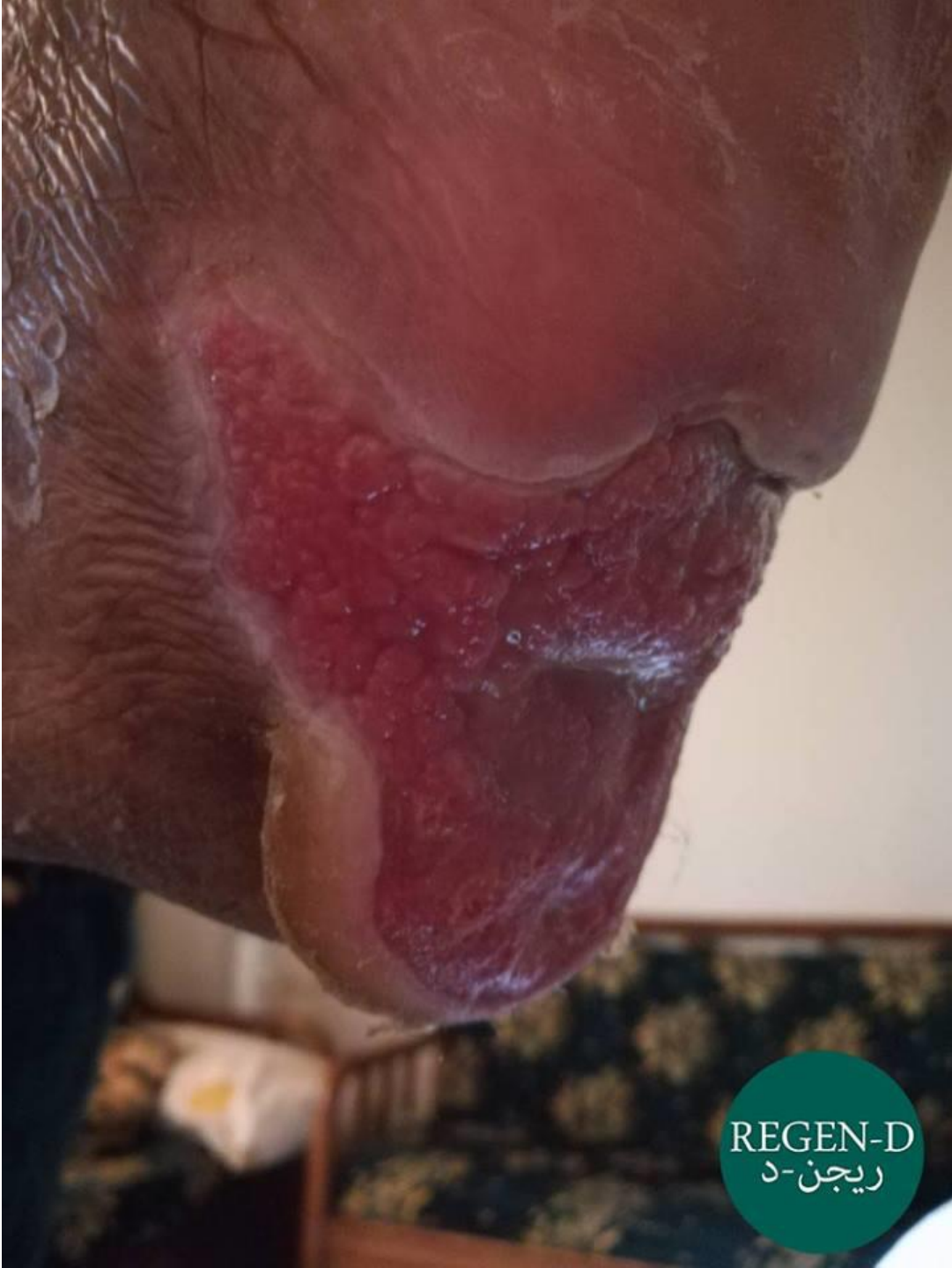

REGEN-D
ریجن-د



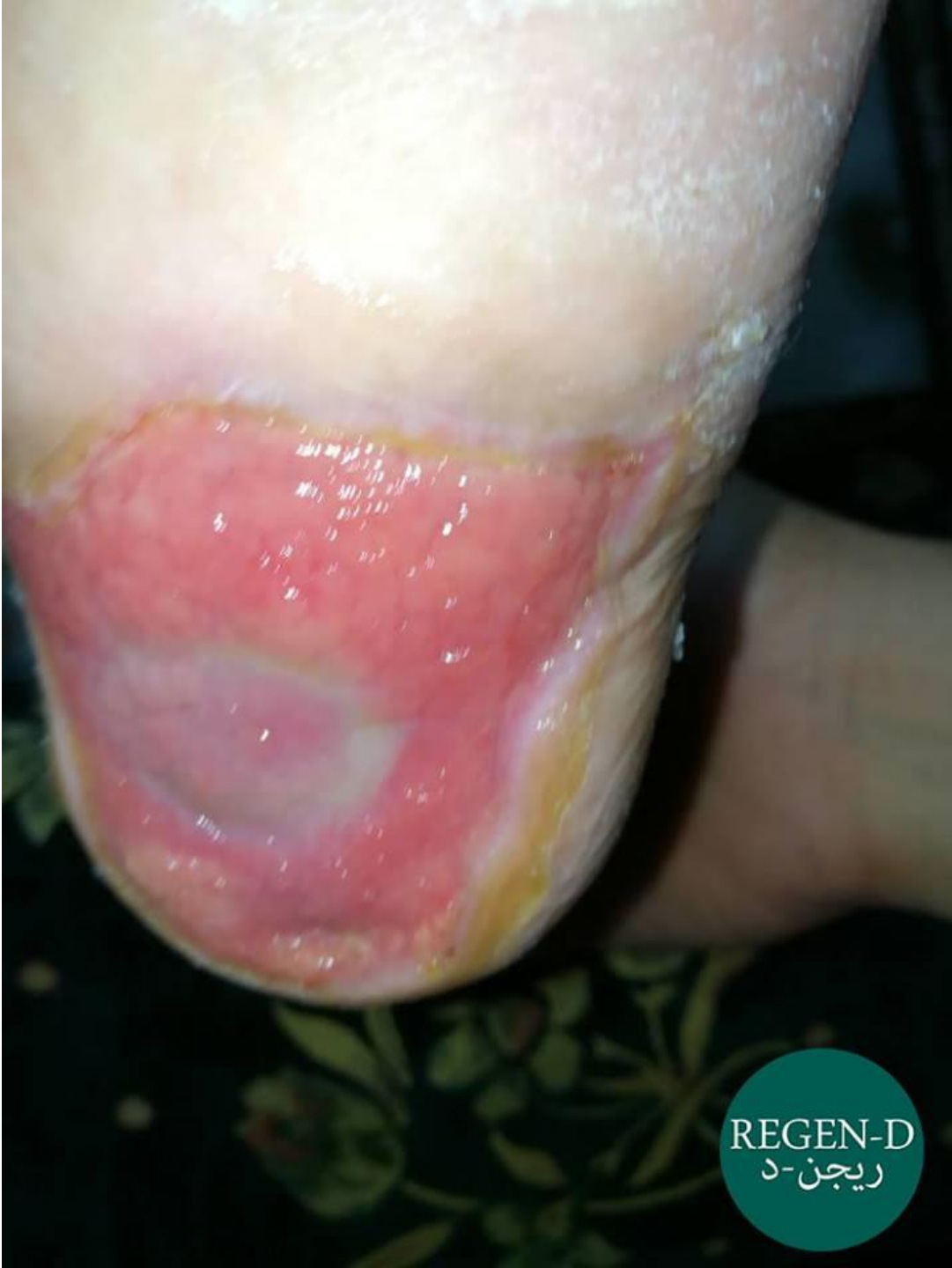

REGEN-D
ریجن-د



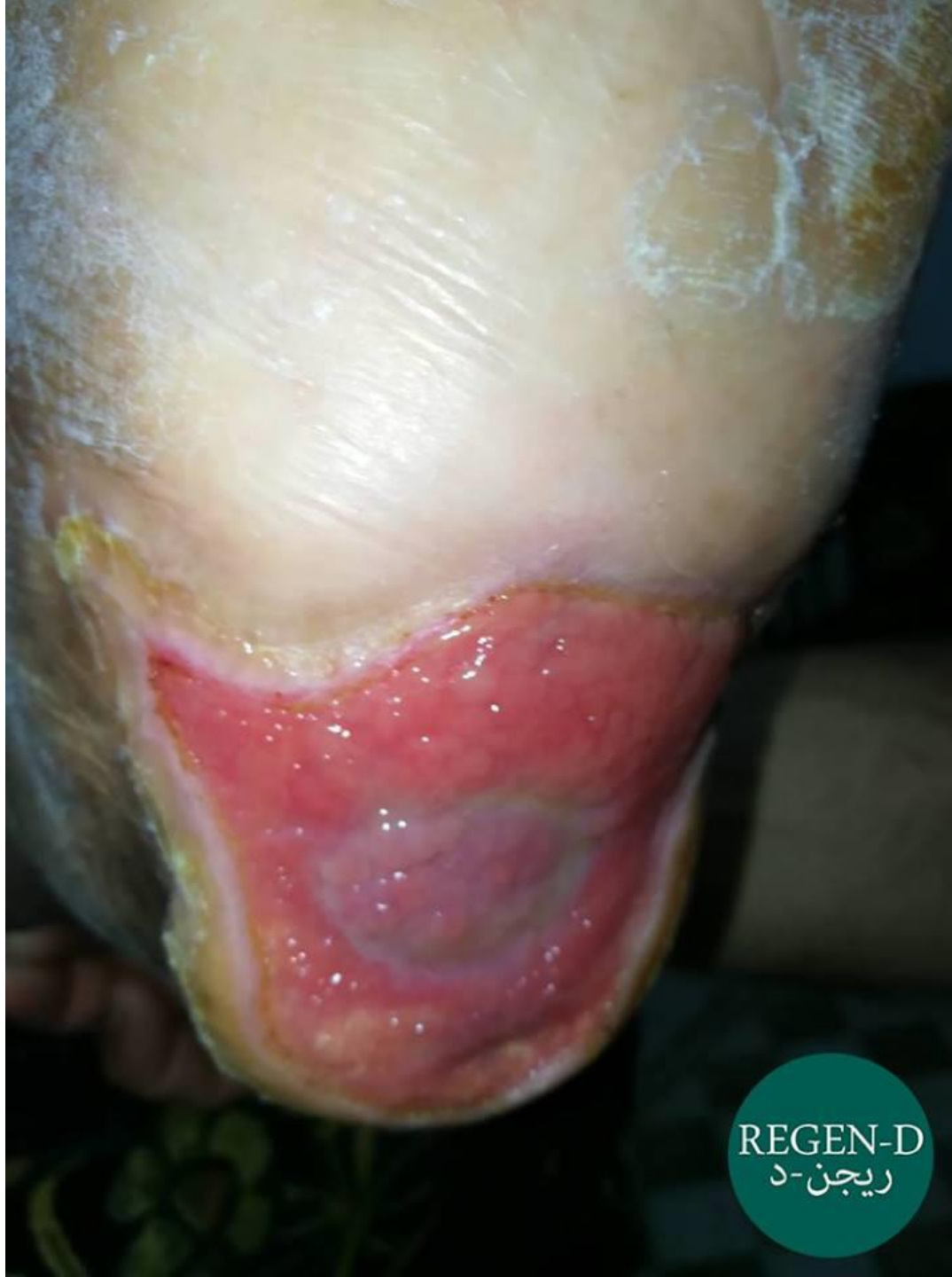

REGEN-D
ریجن-د



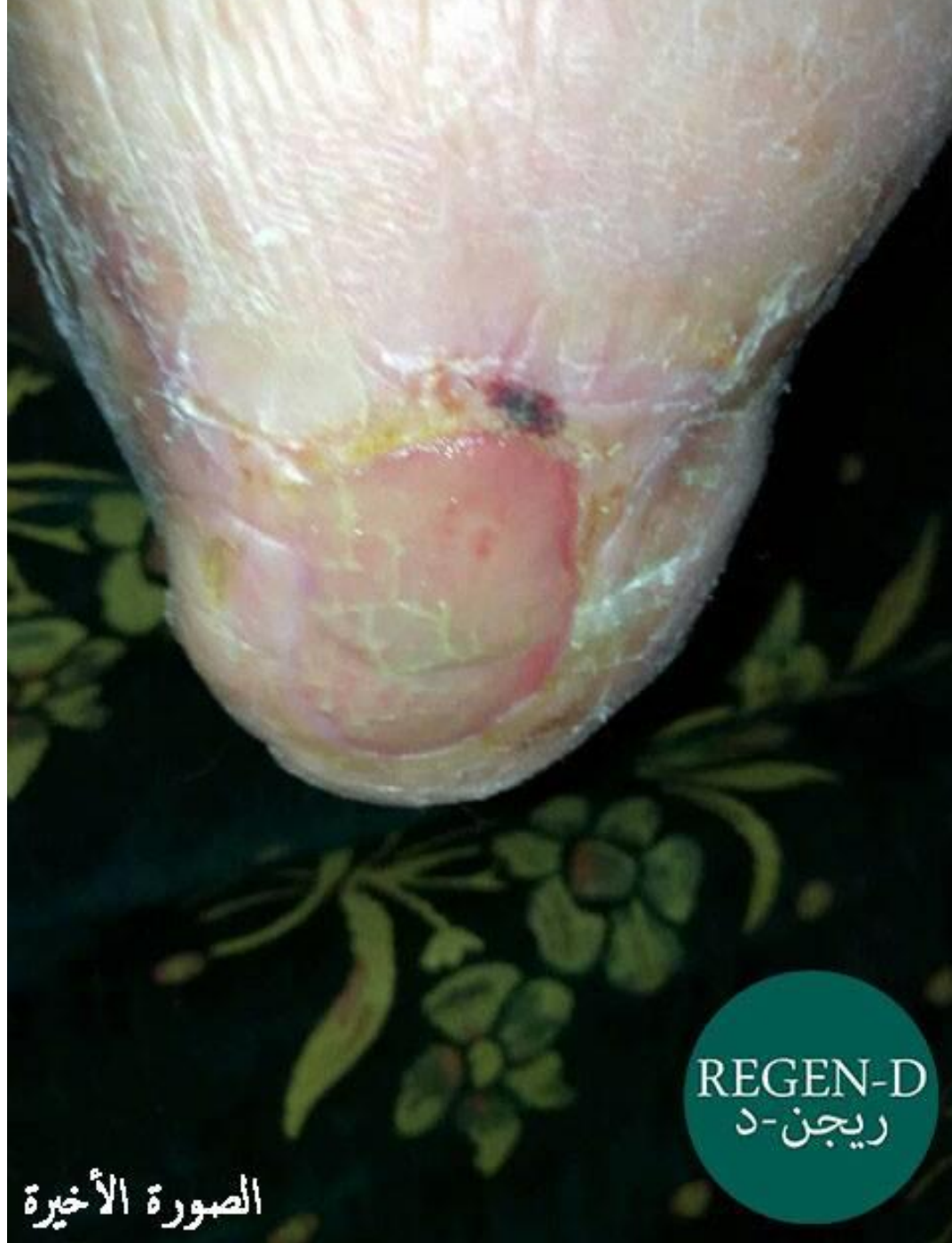

الصورة الأخيرة

REGEN-D
ريجن-د