



## Case 3

- Coccygeal ulcer with a physical damage in the Left buttock (War injury)
- The patient started to use REGEN-D on 10/3/2018 and the physical damage adhered on 20/3/2018
- Attending doctor is Dr. Hikmat Jomaa



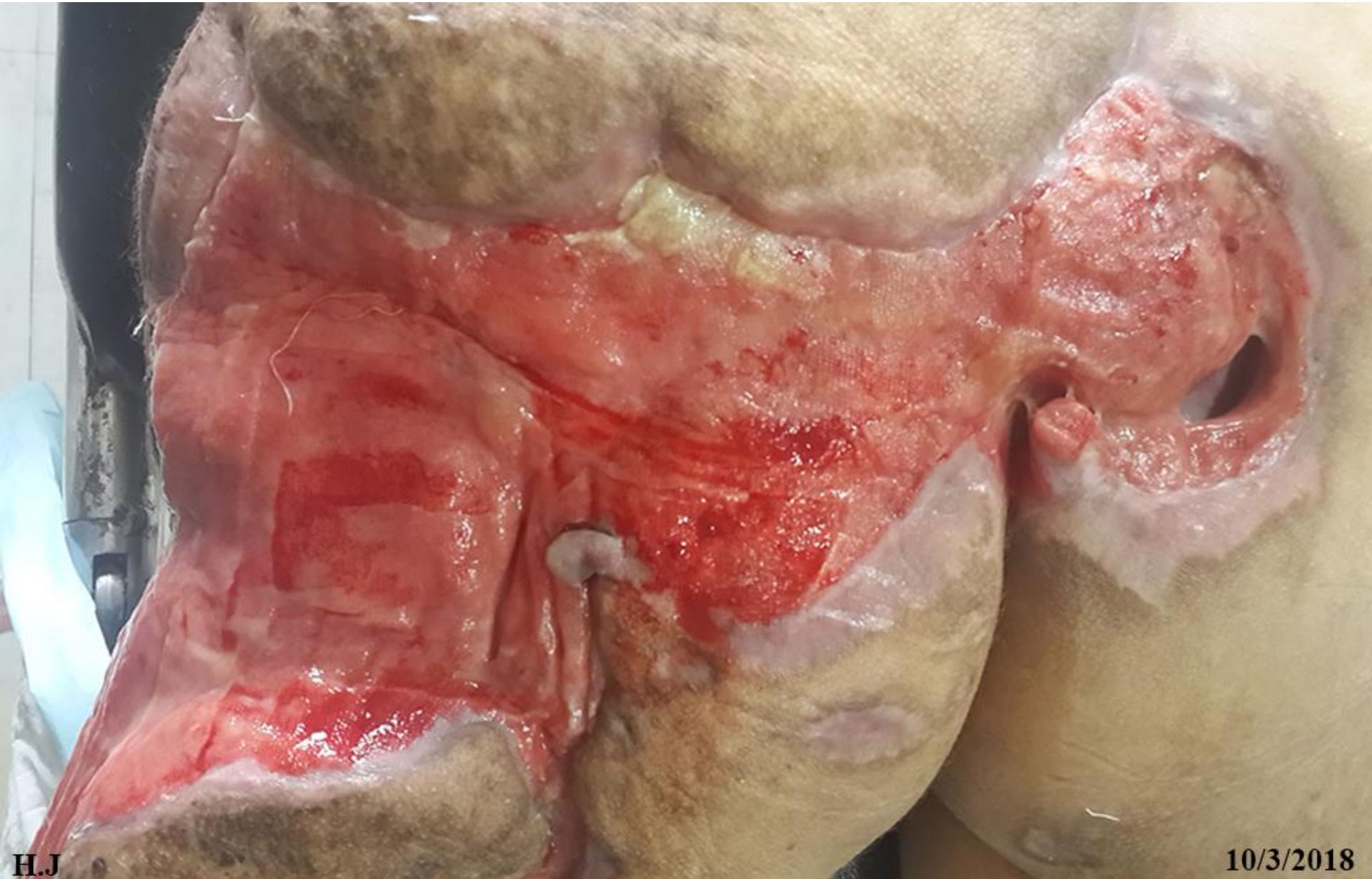

H.J

10/3/2018

