



Case 6

- Left foot hallux amputation with a bad healing of the stump
- The patient started to use REGEN-D on 13/02/2018
- Attended doctor: Dr. Abd Al Razaq Abd Al Aziz



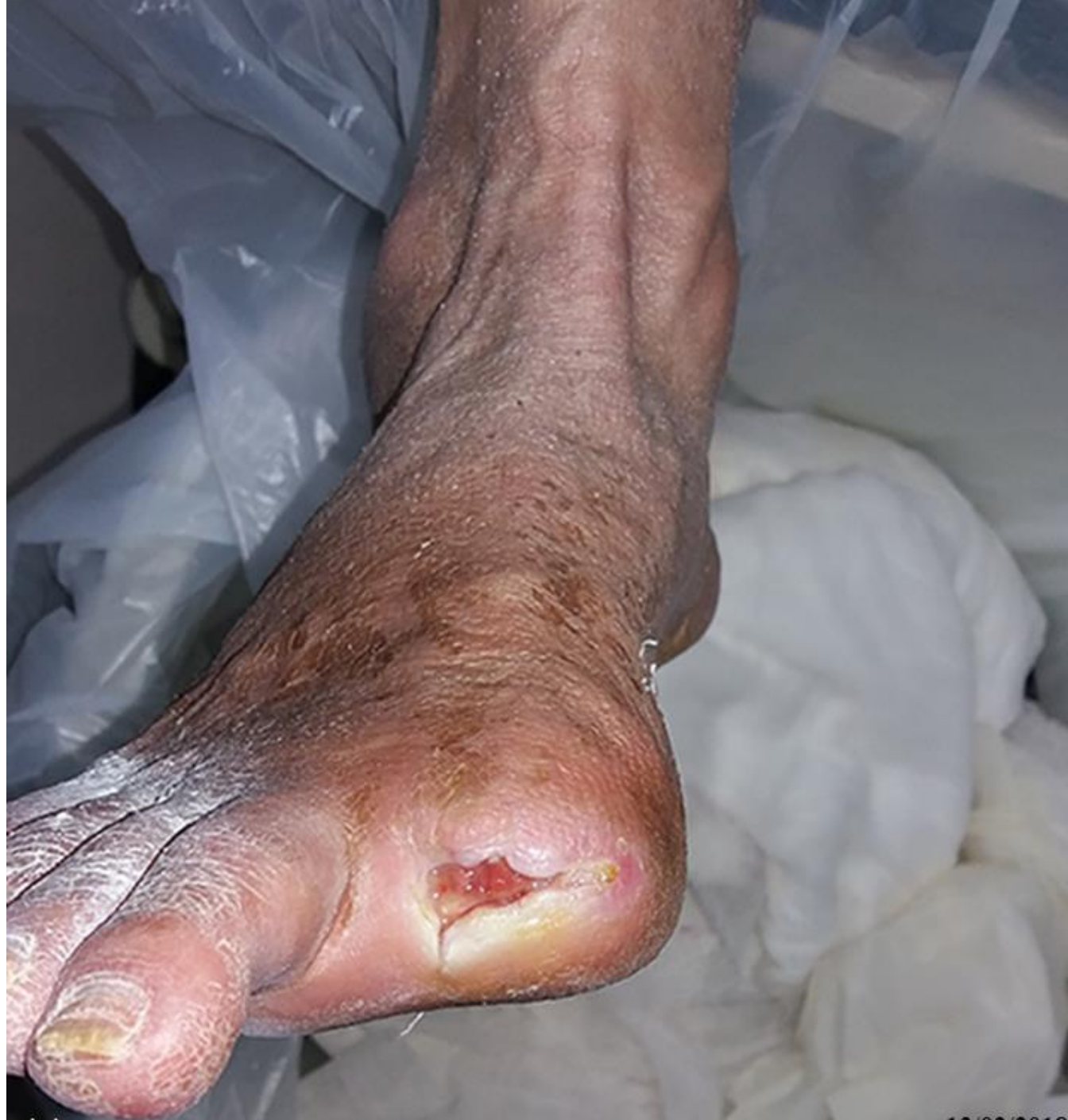

A.A

13/02/2018



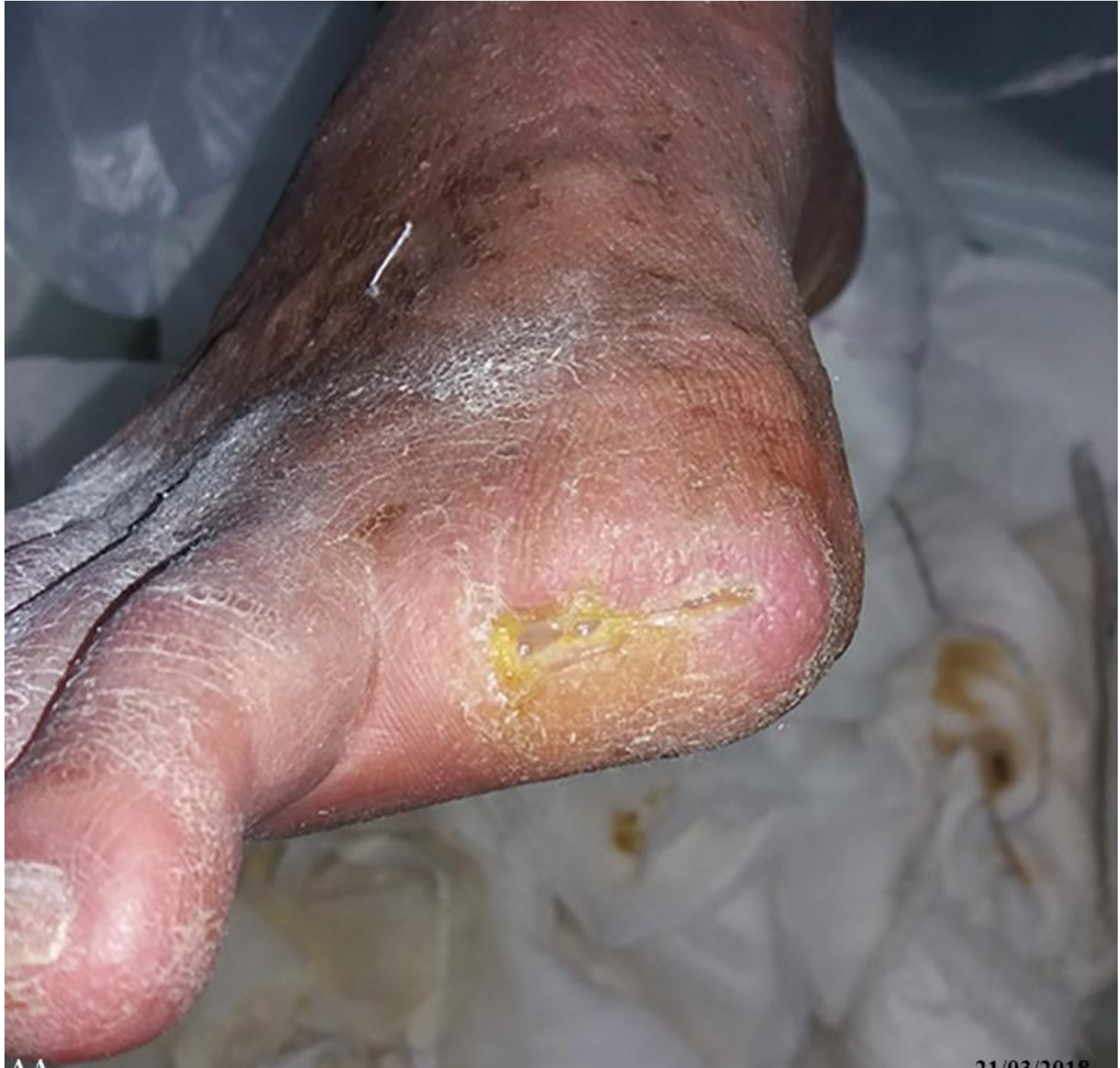

A.A

21/03/2018



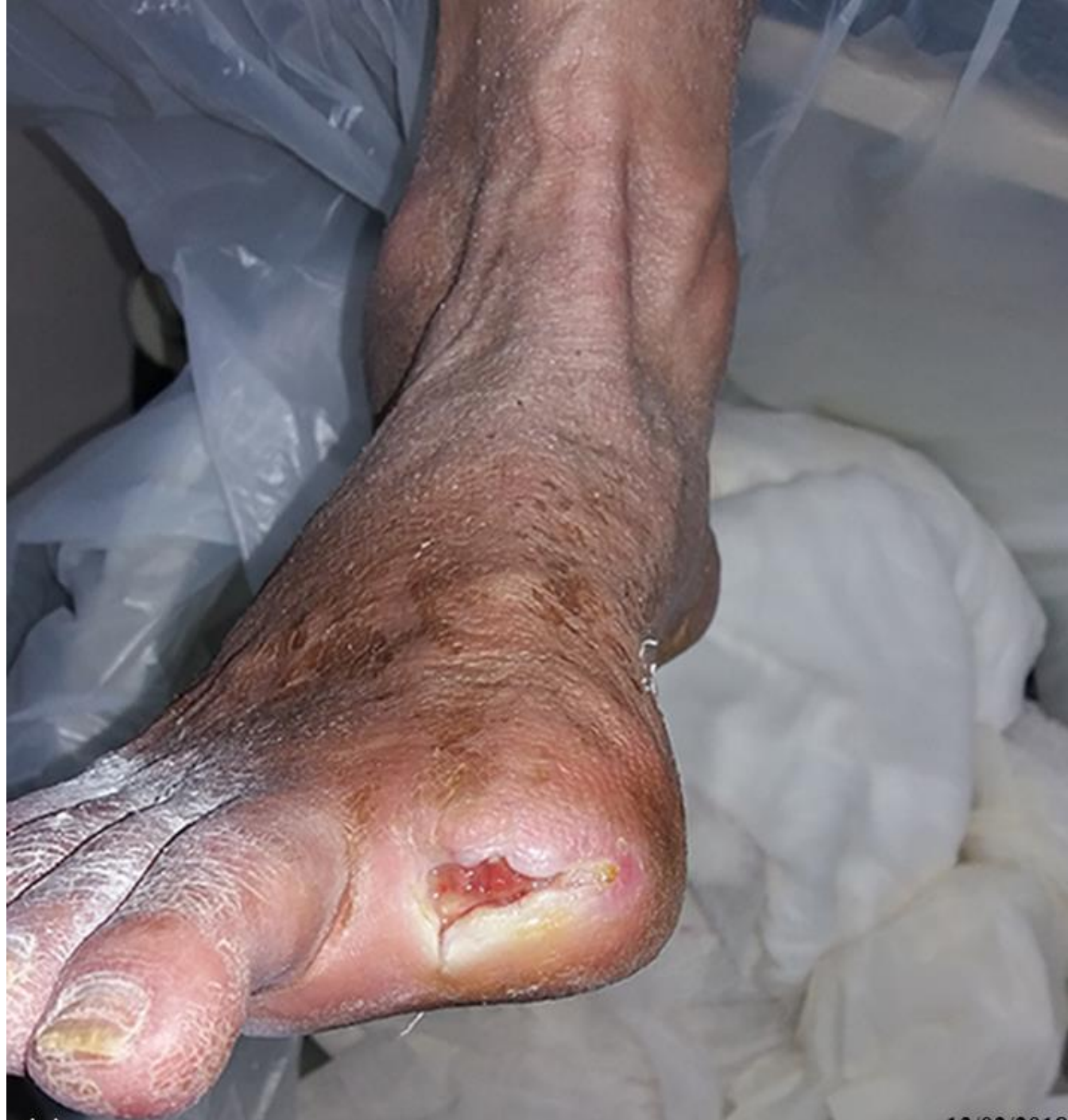

A.A

13/02/2018



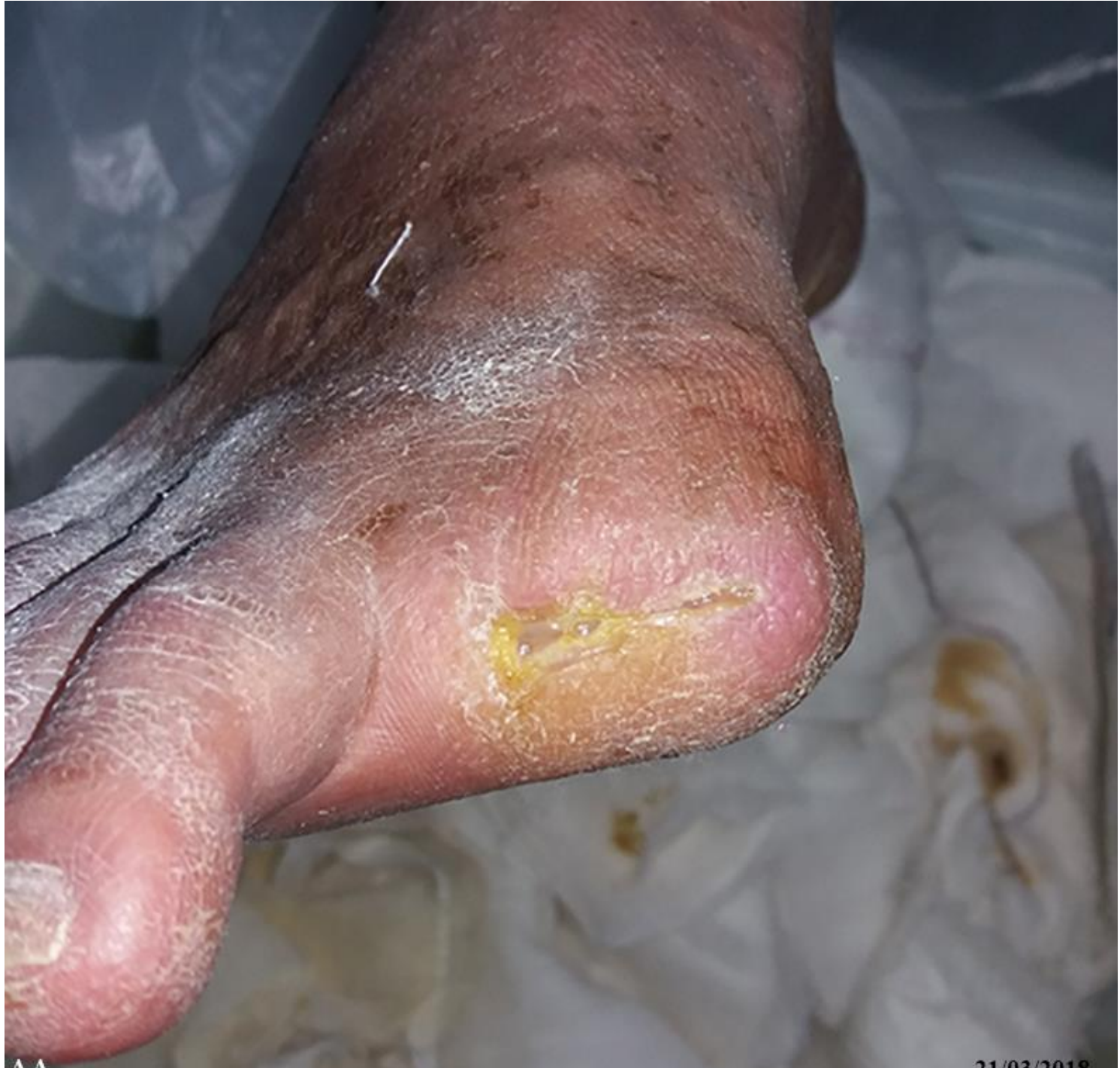

A.A

21/03/2018